



He staining. Hair follicles in skin

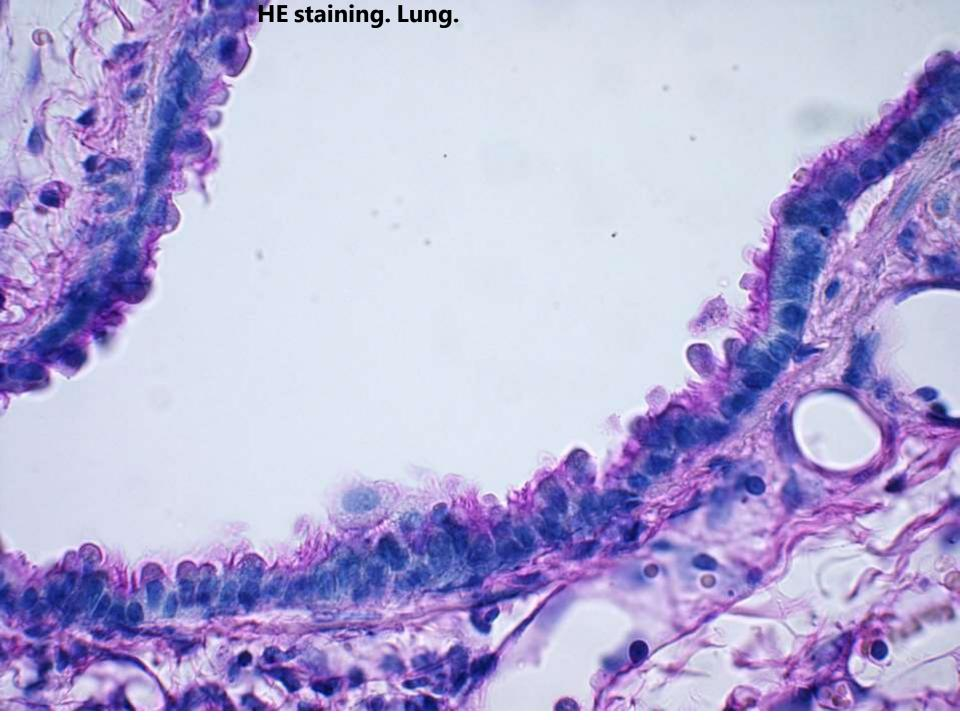

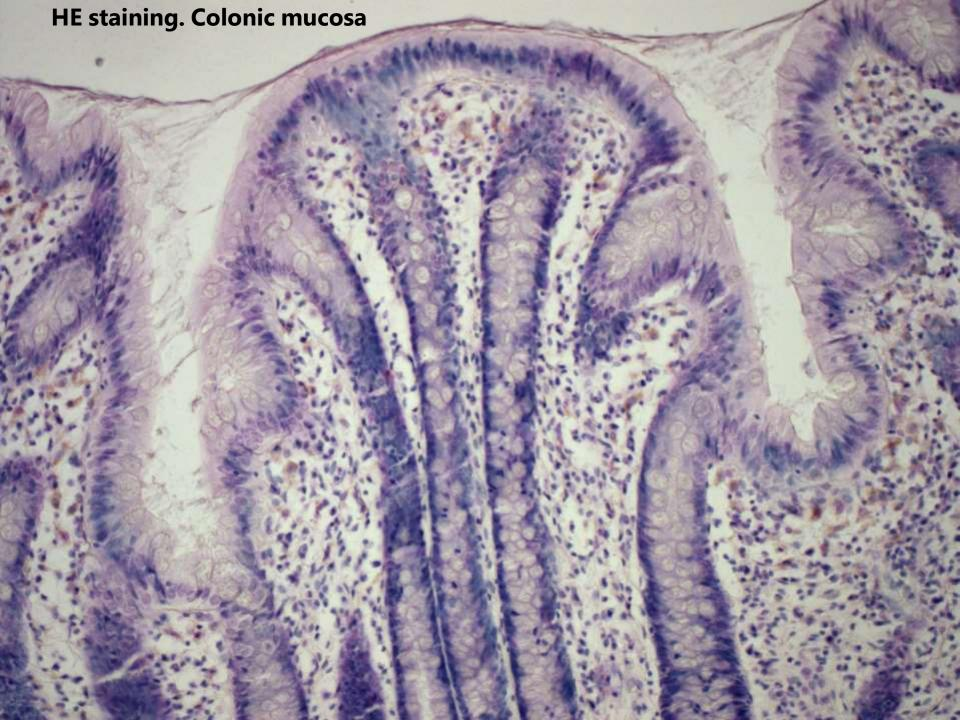

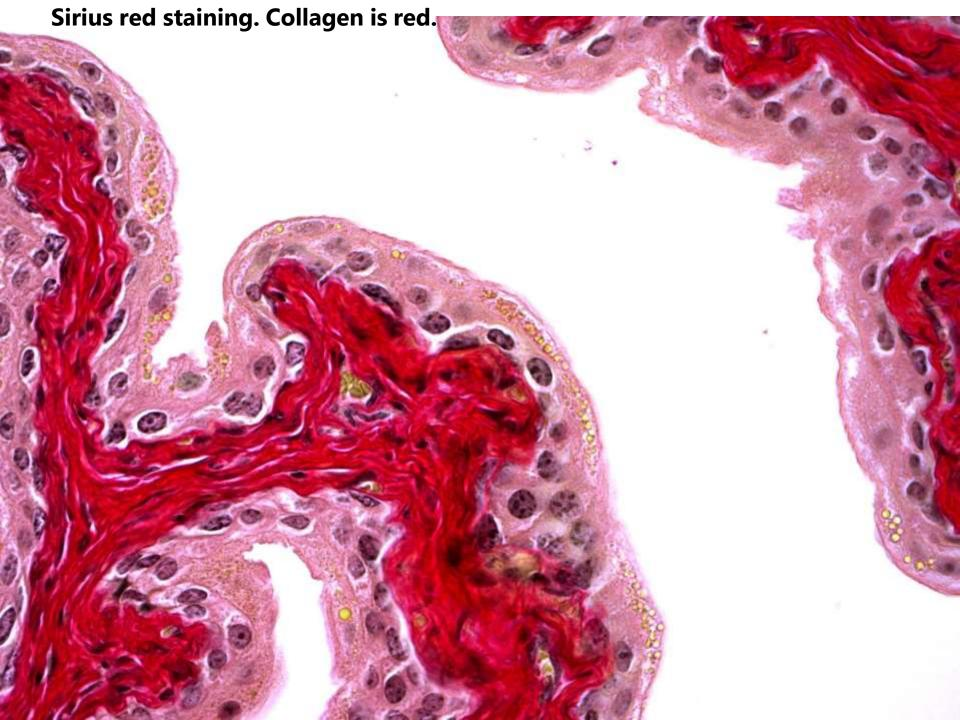

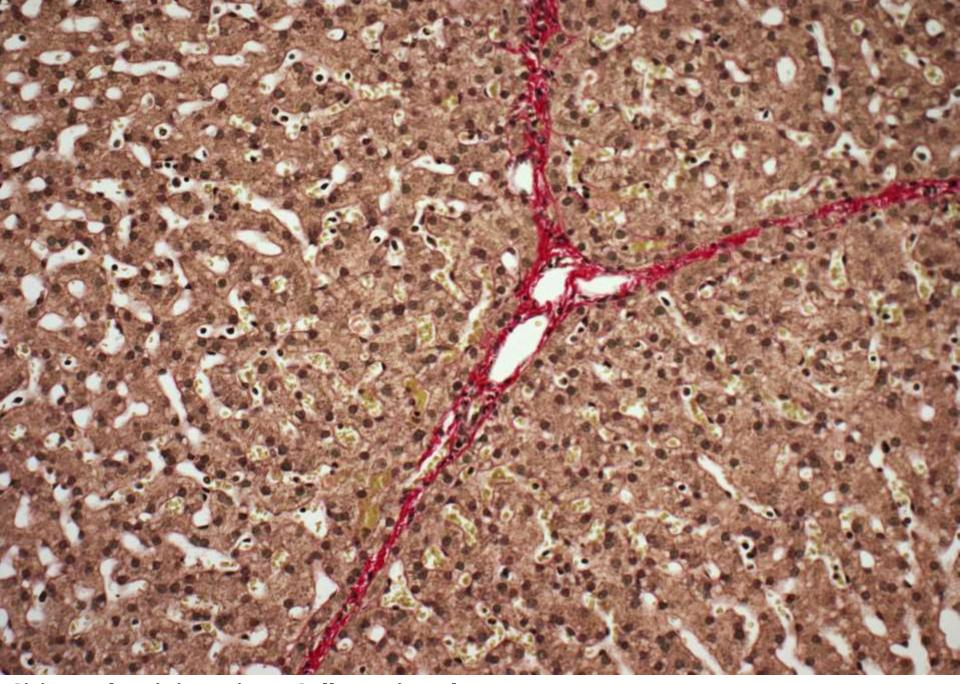

Sirius red staining. Liver. Collagen is red.

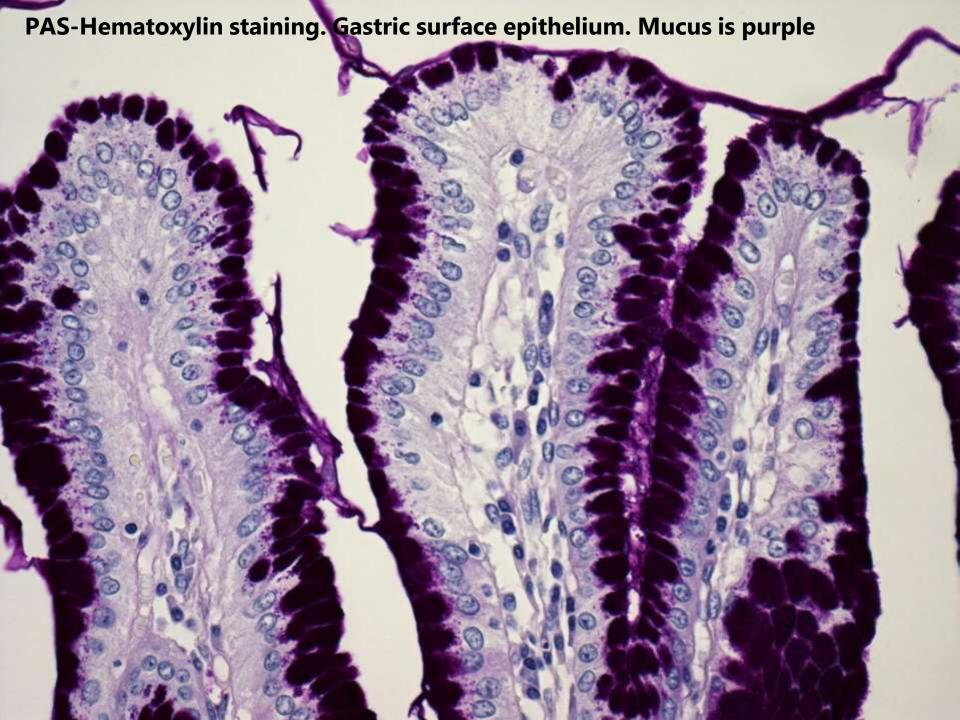

PAS-Hematoxylin staining. Goblet cells and brush border (glycoproteins) are purple

